

These images in this document are courtesy of the listed institutions for educational purposes only and cannot be reproduced without the express written consent of Science Friday and the listed institutions.



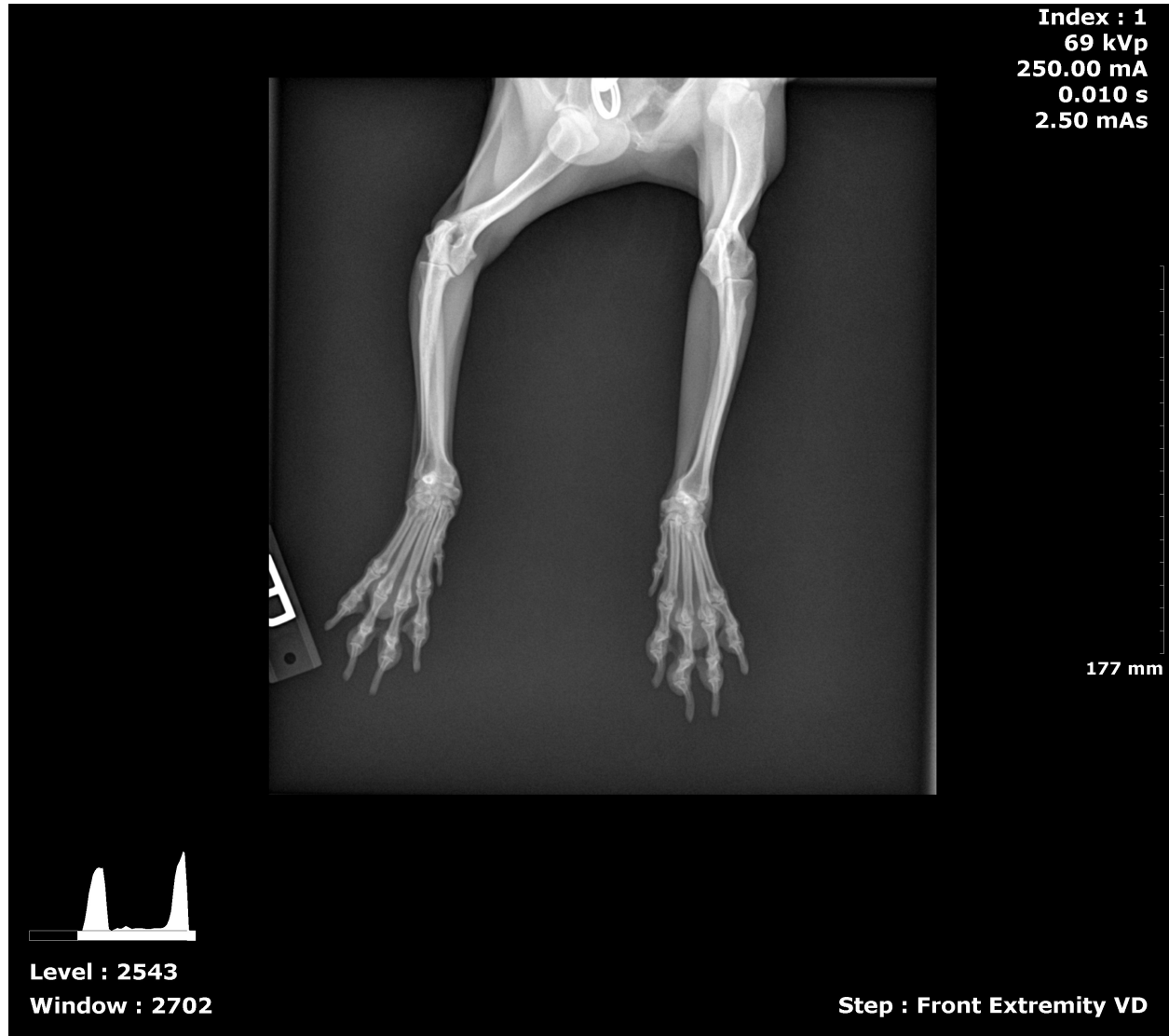

Chihuahua  
*Canis lupus familiaris*  
Image Courtesy of Southgate Animal Hospital



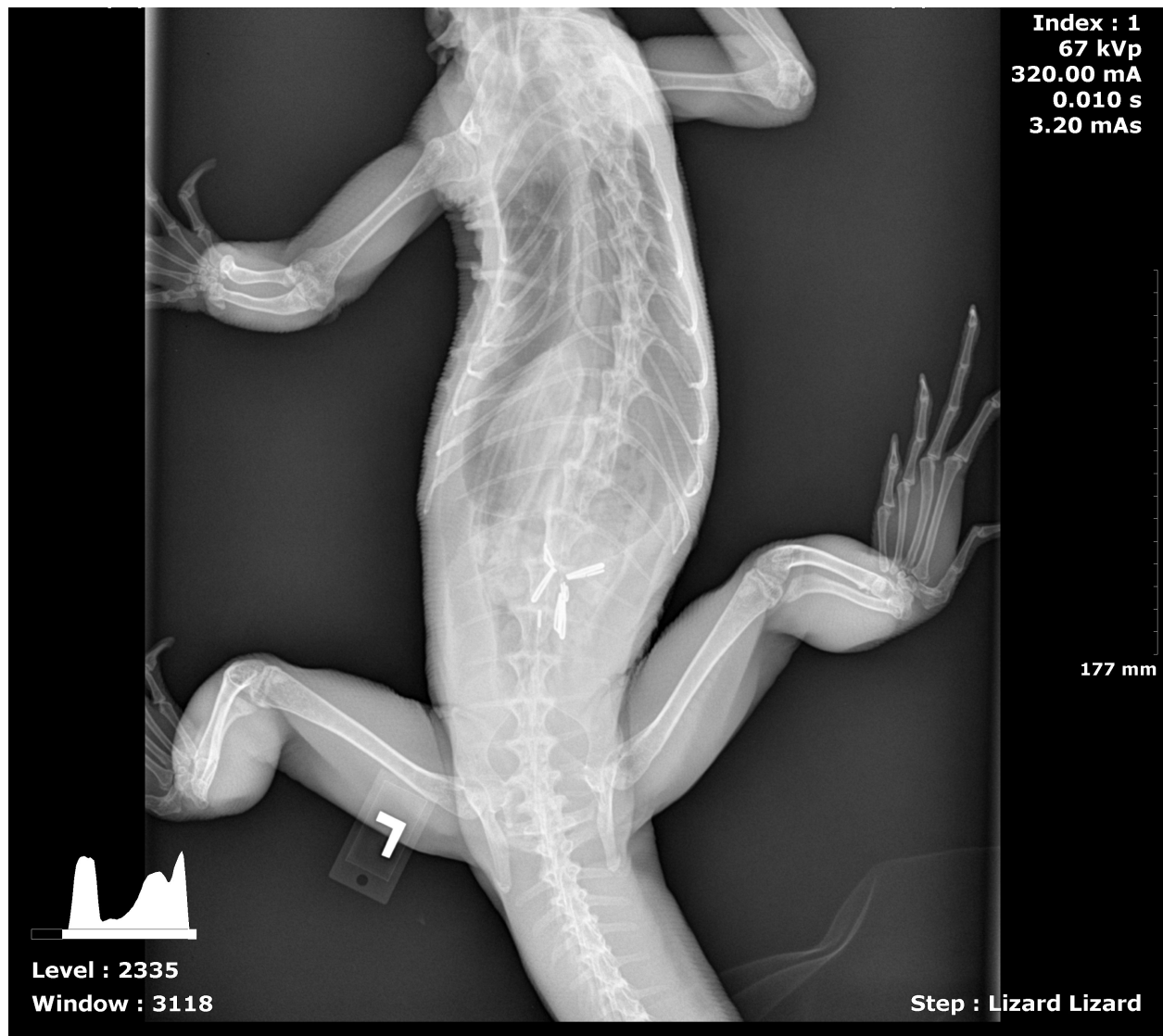

Green Iguana  
*Iguana iguana*  
Image Courtesy of Southgate Animal Hospital



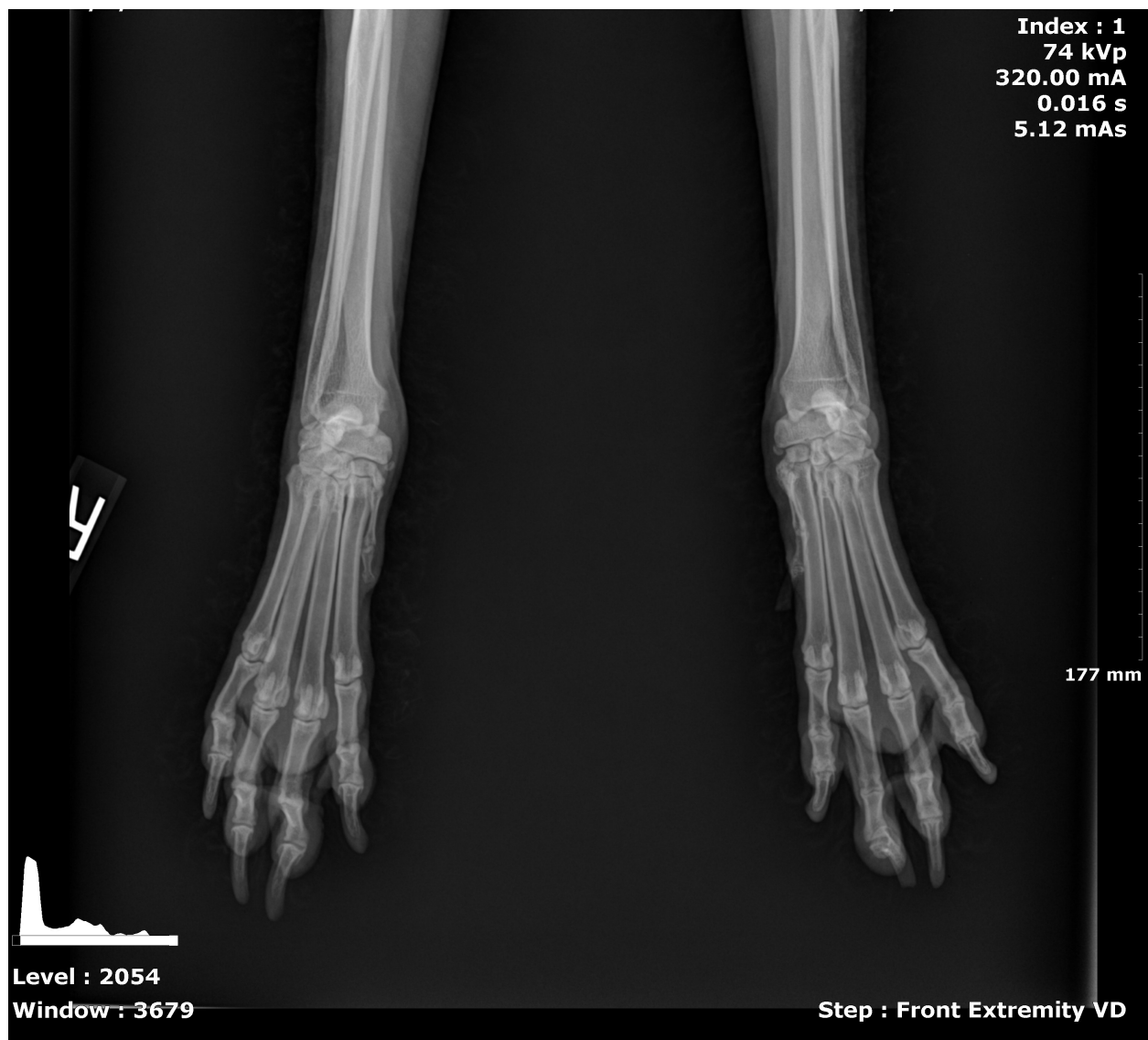

Poodle  
*Canis lupus familiaris*  
Image Courtesy of Southgate Animal Hospital



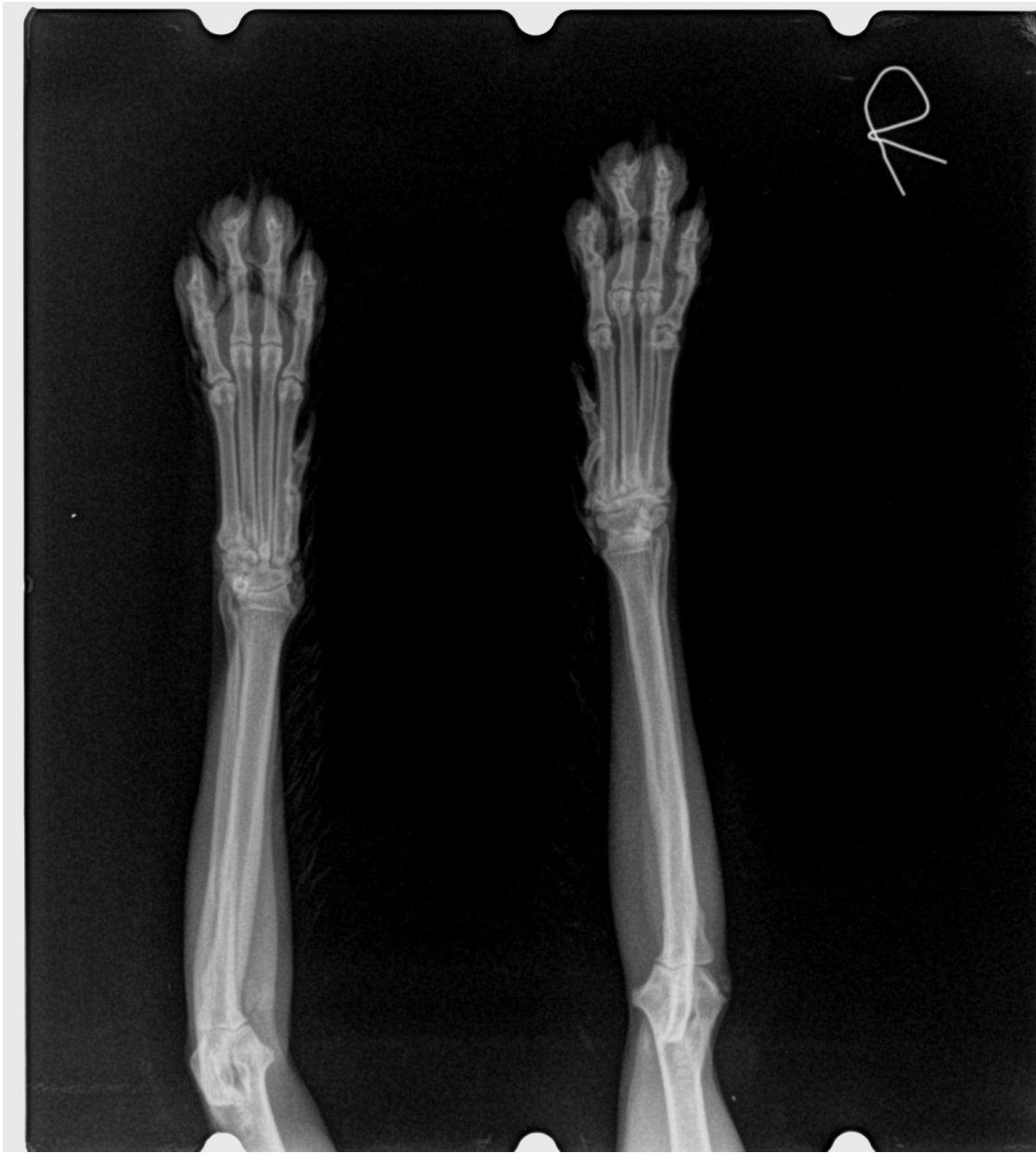

Gray Fox

*Urocyon cinereoargenteus*

Image Courtesy of Red River Zoo, Fargo, ND





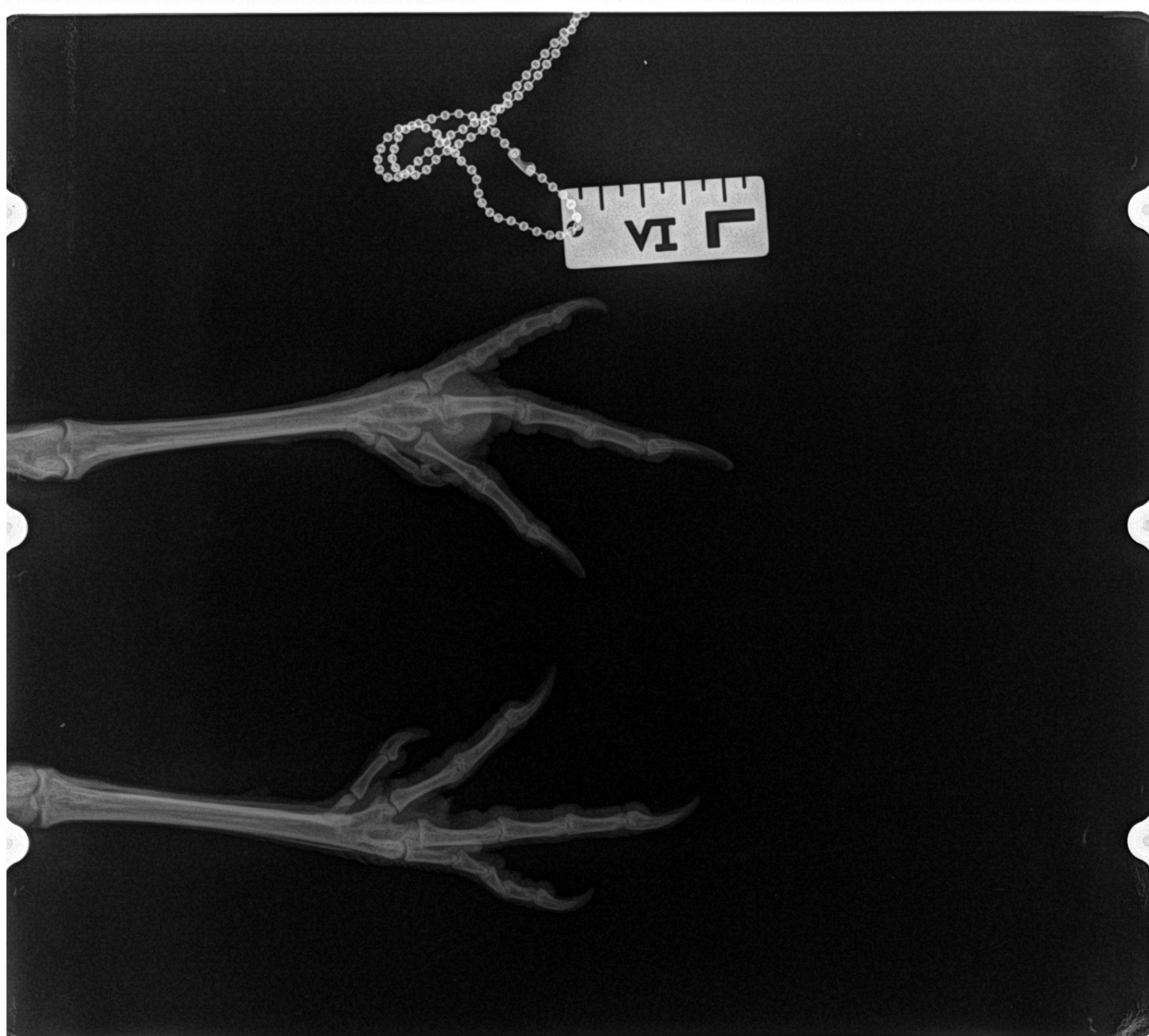

Brown Eared Pheasant  
*Crossoptilon mantchuricum*  
Image Courtesy of Red River Zoo, Fargo, ND



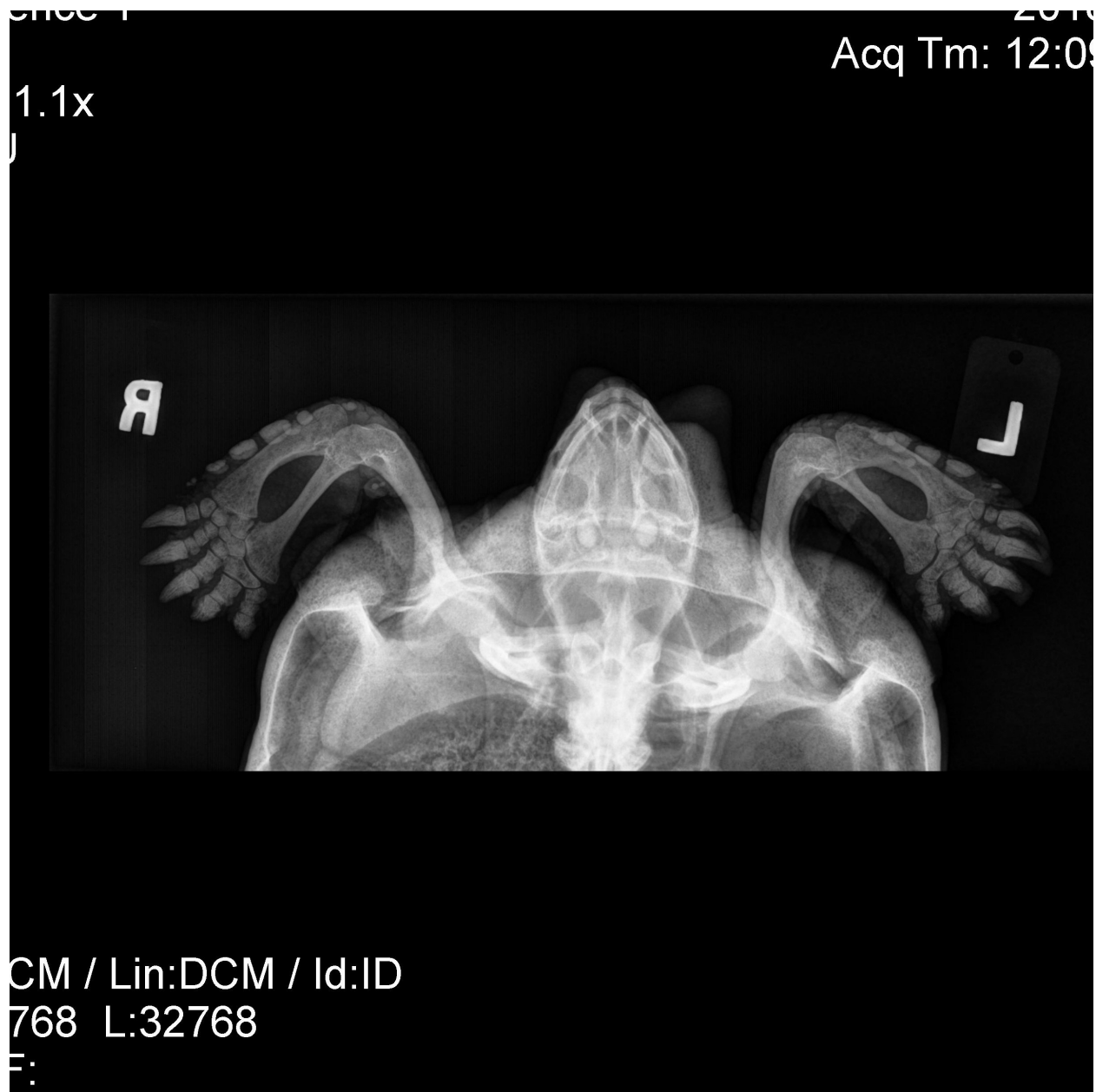

Gopher Tortoise  
*Gopherus polyphemus*

Image Courtesy of National Mississippi River Museum and Aquarium

science  
FRIDAY



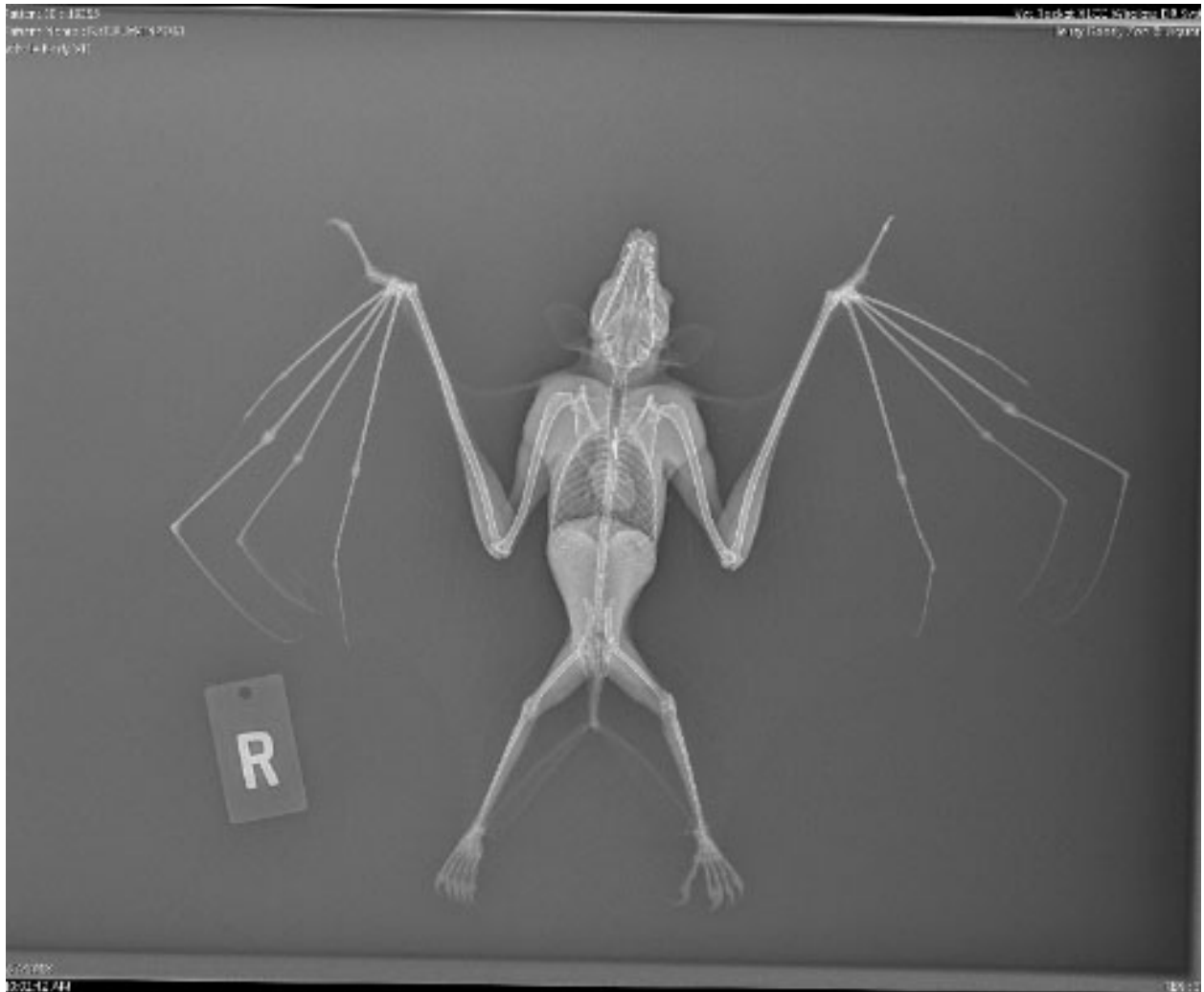

Ruwenzori Long-Haired Fruit Bat  
*Rousettus lanosus*

Image Courtesy of Conservation Medicine Program, Omaha's Henry Doorly  
Zoo and Aquarium



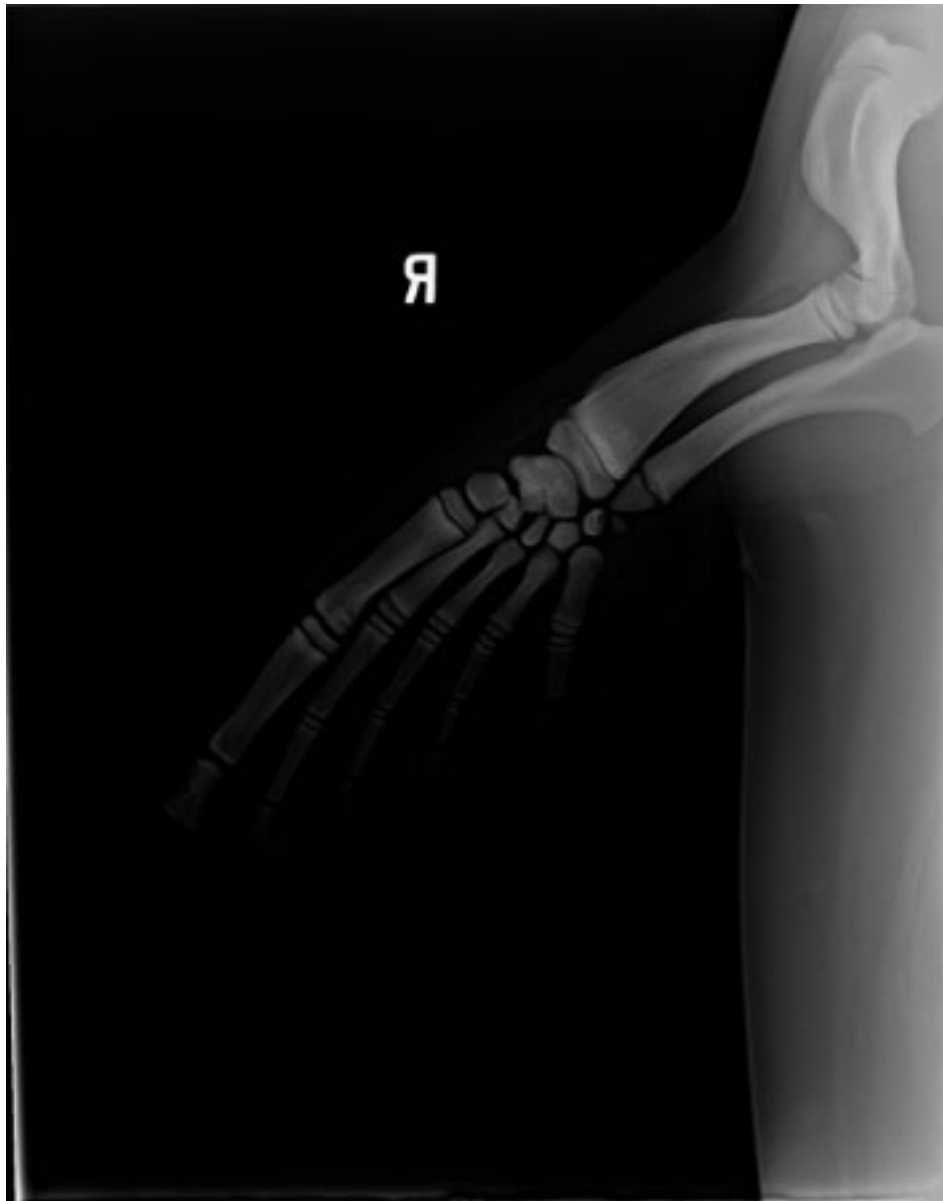

California Sea Lion  
*Zalophus californianus*

Image Courtesy of Conservation Medicine Program, Omaha's Henry Doorly  
Zoo and Aquarium

science  
FRIDAY



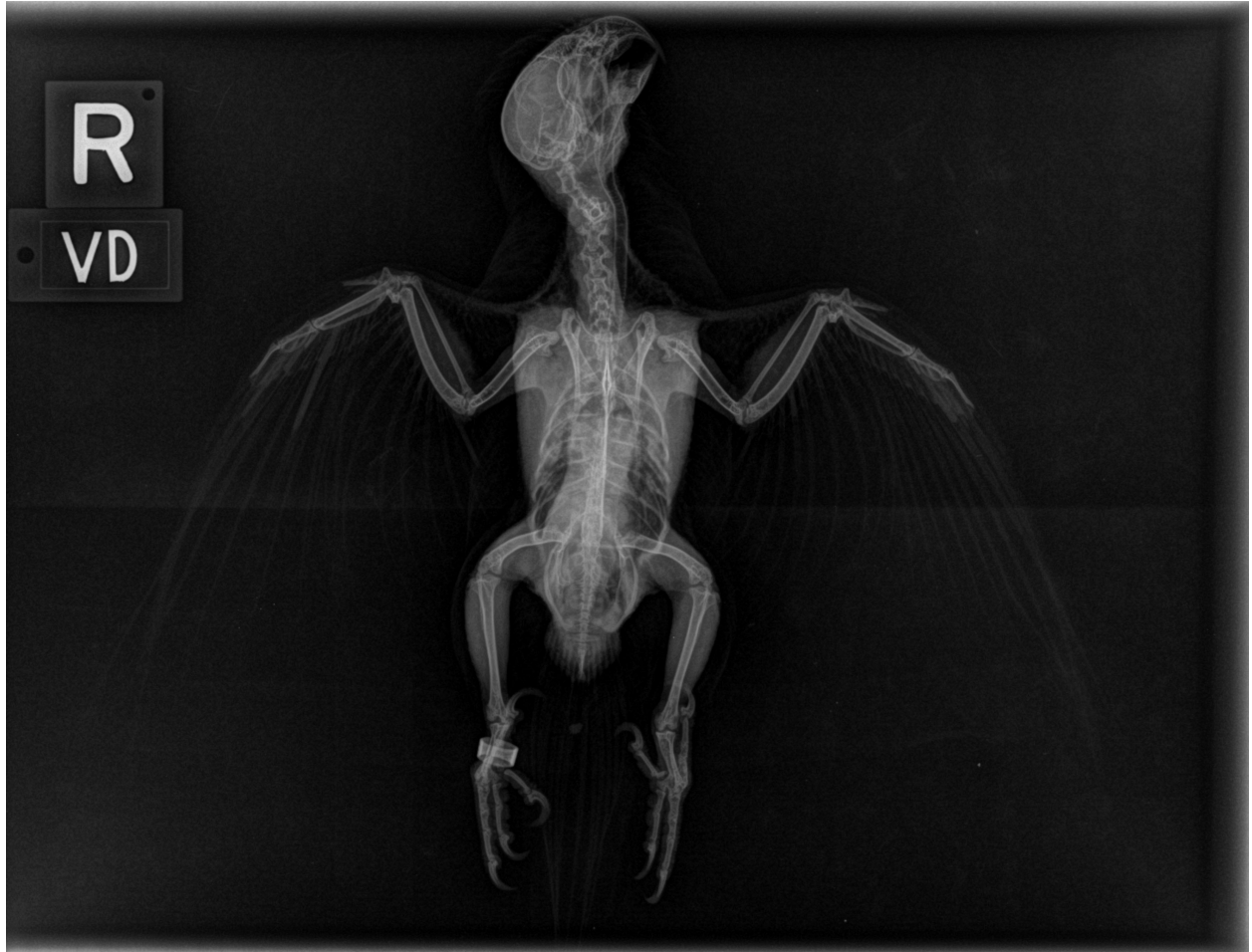

Green-Naped Lorikeet  
*Trichoglossus haematodus*  
Credit to the North Carolina Aquariums



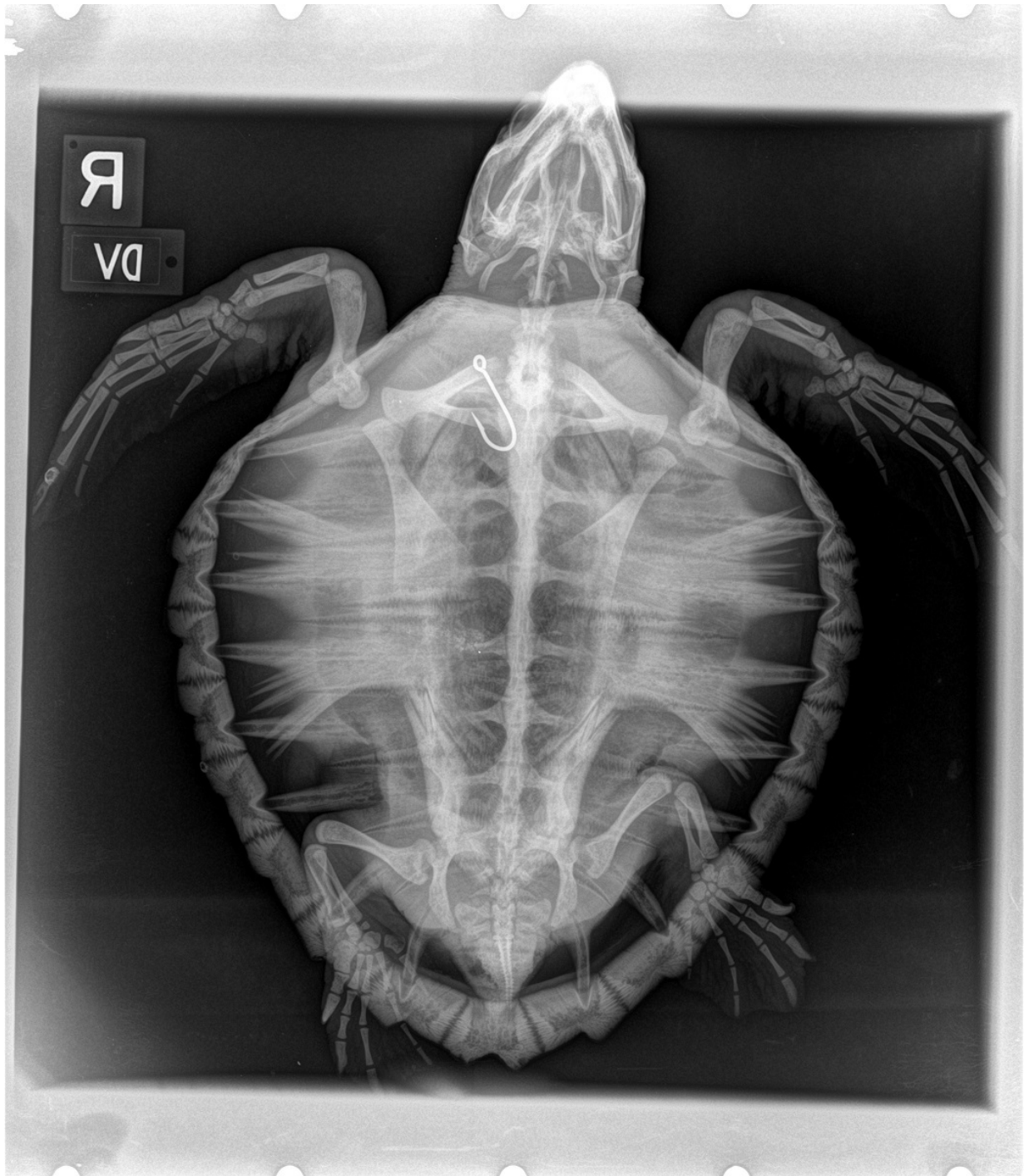

Kemp's Ridley Sea Turtle  
*Lepidochelys kempii*  
Credit to the North Carolina Aquariums

science  
FRIDAY



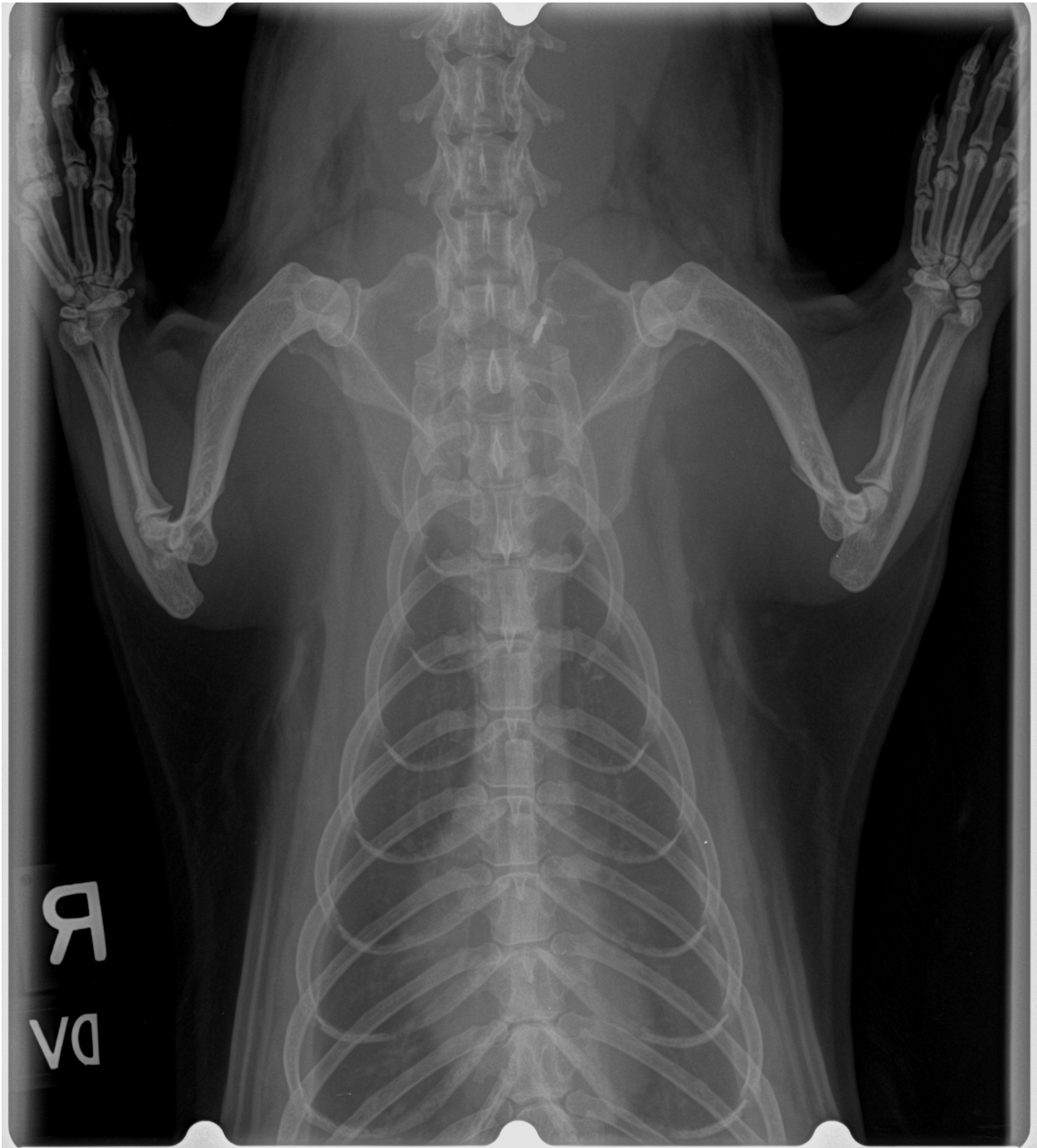

River Otter

*Lontra canadensis*

Credit to the North Carolina Aquariums

science  
FRIDAY





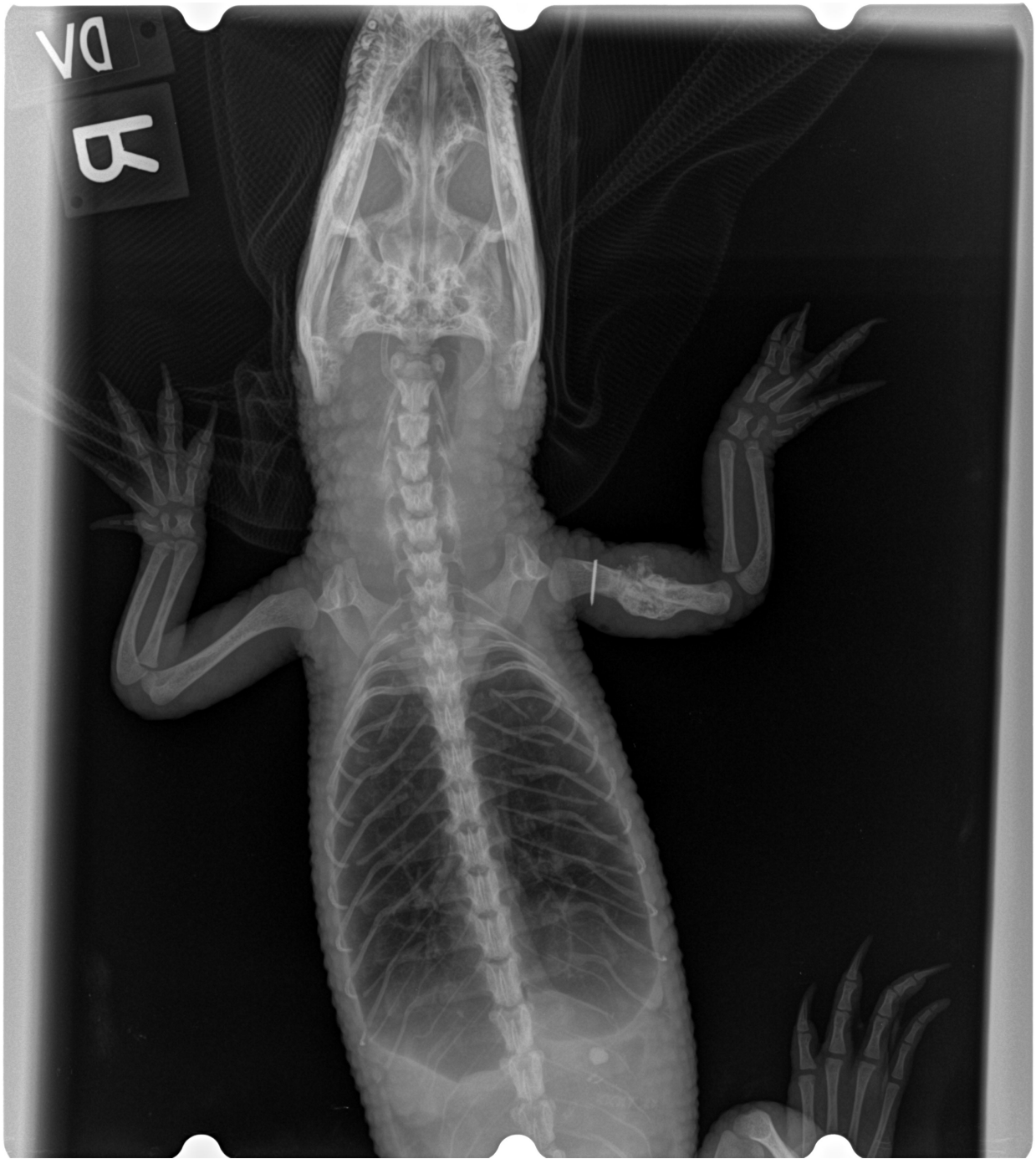

American Alligator

*Alligator mississippiensis*

Credit to the North Carolina Aquariums

science  
FRIDAY



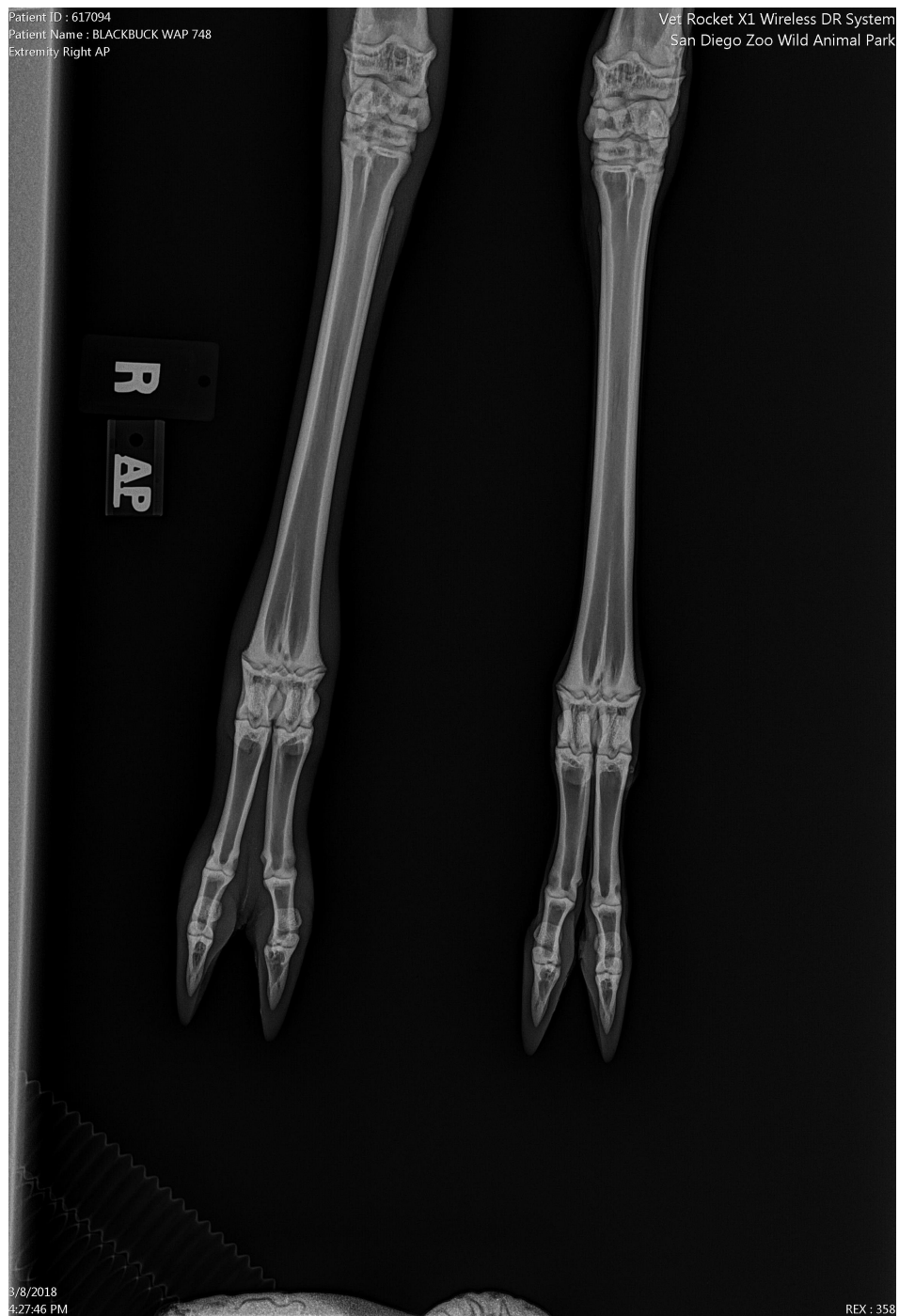

Black Buck  
*Antelope cervicapra*  
Image Courtesy of San Diego Zoo Global

science  
FRIDAY

Patient ID : 600452  
Patient Name : HORSE PRZWALSKI  
Extremity Left AP

Vet Rocket X1 Wireless DR System  
San Diego Zoo Wild Animal Park



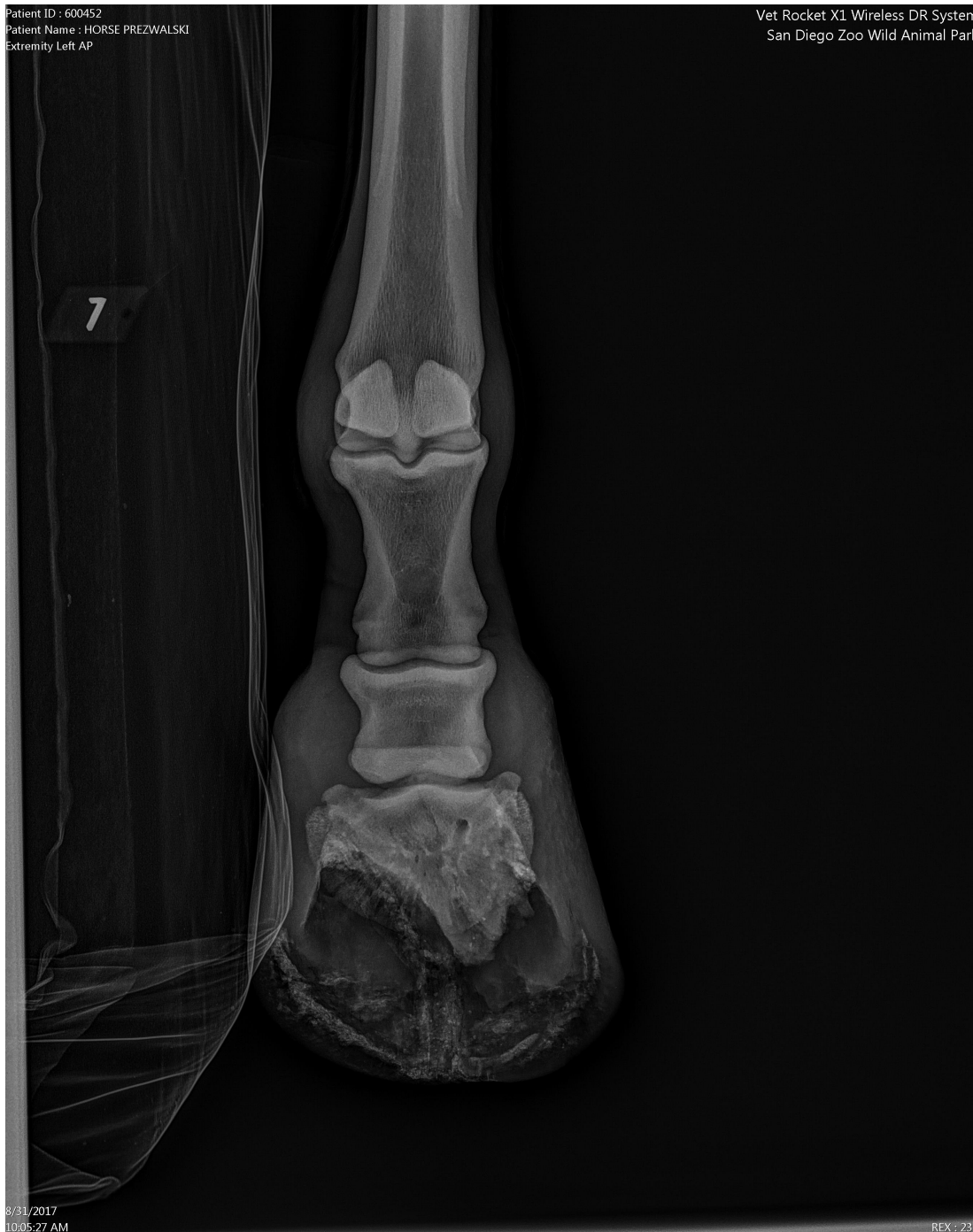

Pzewalski horse  
*Equus ferus przewalskii*  
Image Courtesy of San Diego Zoo Global





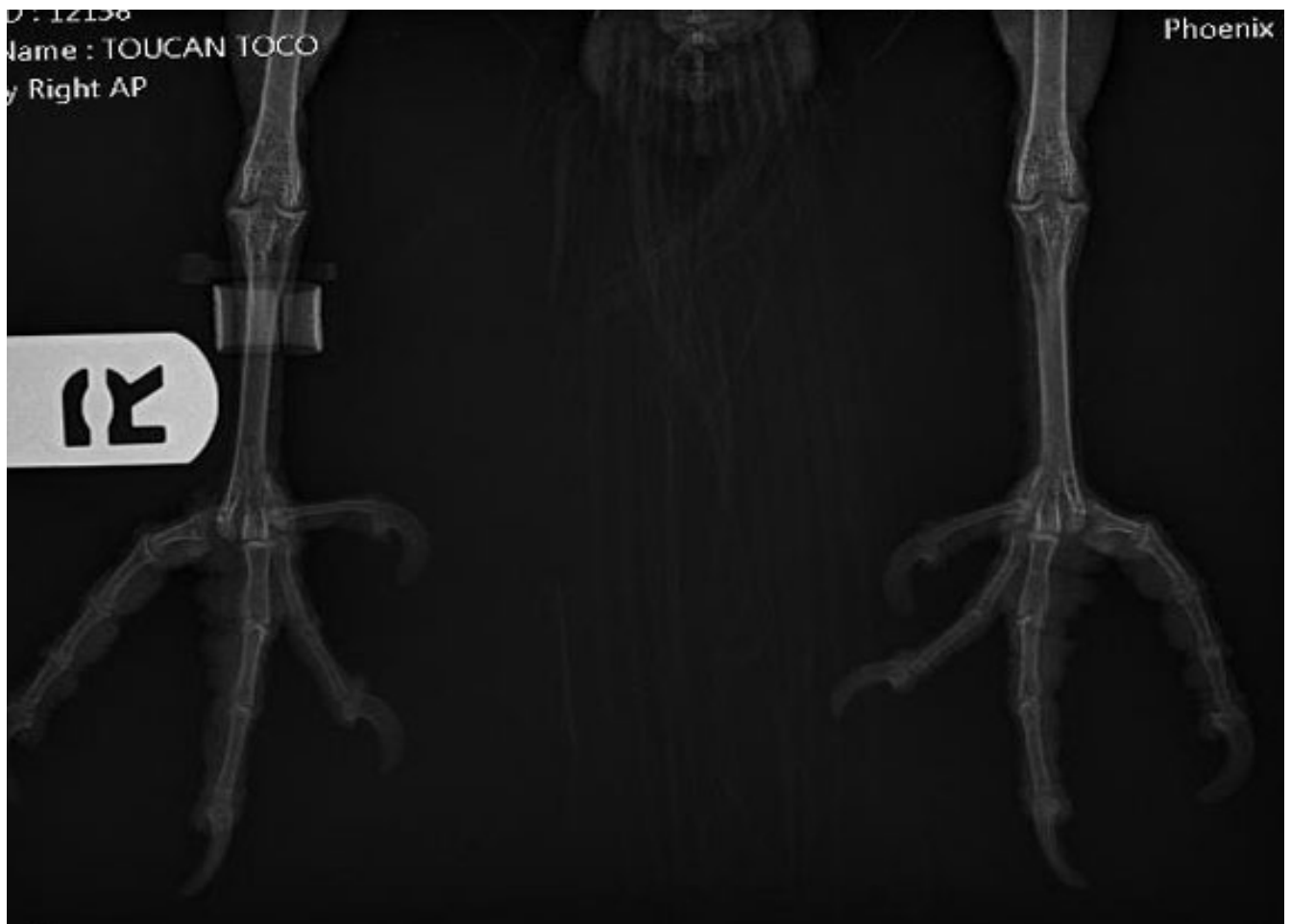

Toco Toucan  
*Ramphastos toco*  
Image Courtesy of Phoenix Zoo